MOTOR POINTS OF DORSAL ASPECT OF LEFT ARM.



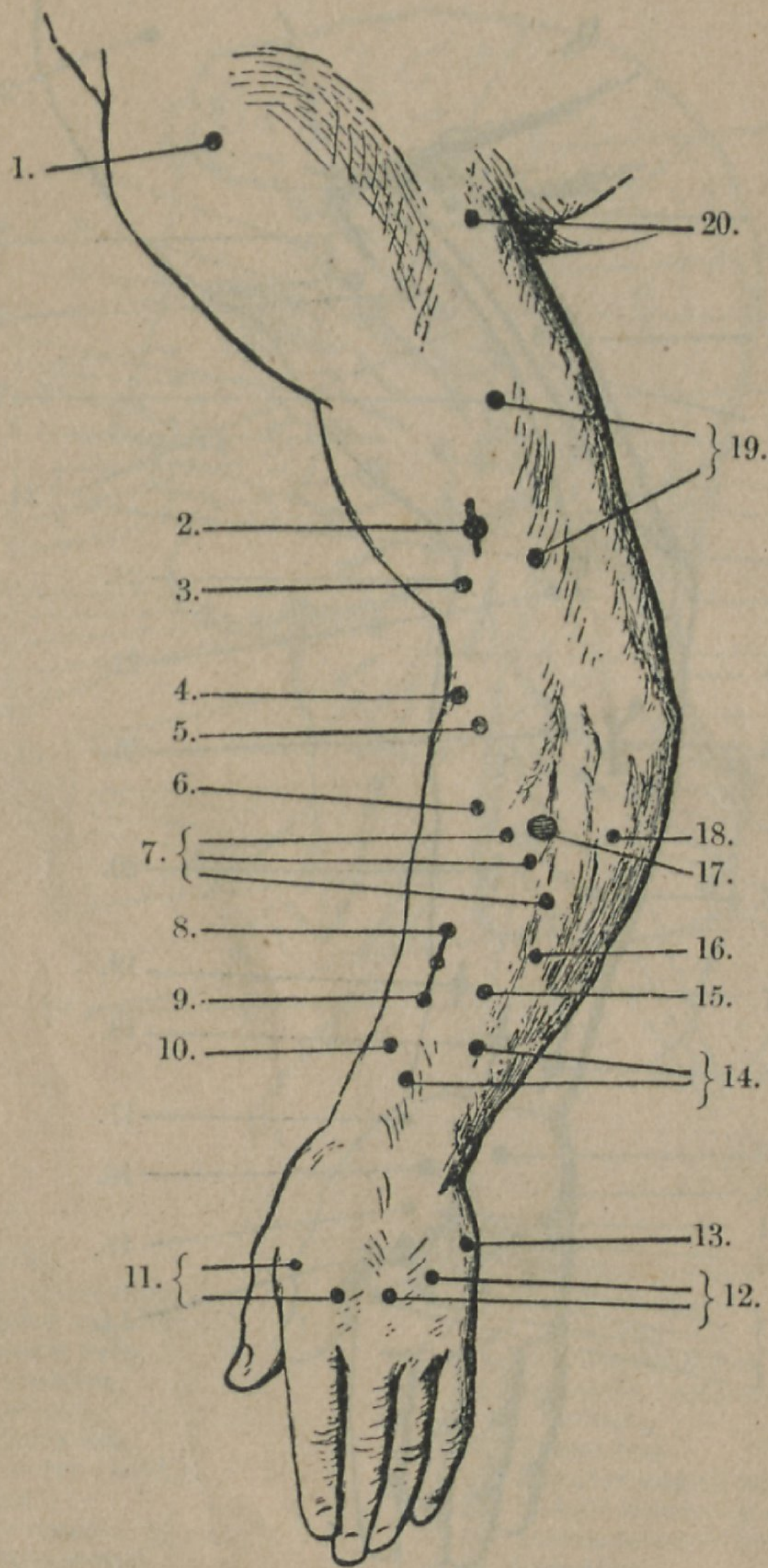

1. Deltoideus (post. port.).
2. *Musculo-spiral nerve.*
3. Brachialis anticus.
4. Supinator longus.
5. Extens. carp. rad. long.
6. Extens. carp. rad. brev.
7. Extens. comm. digit.
8. Extens. indicis.
9. Ext. oss. metac. poll.
10. Ext. prim. intern. poll.

11. Interossei dorsal. (I et II).
12. Interossei dorsal. (III et IV).
13. Abduct. min. digiti.
14. Ext. sec. intern. poll.
15. Extens. indicis.
16. Extens. min. digiti.
17. Supinator brevis.
18. Extens. carpi ulnar.
19. Triceps (cap. ext.).
20. Triceps (cap. long.).