RELATION OF SEMICIRCULAR CANALS TO FLOOR OF MASTOID ANTRUM

The same preliminary ablation of the mastoid process has been done as shown in stereograms No. 27 and No. 28, with the addition of the opening of the posterior semi-circular canal. The relative position of the semi-circular canal to the mastoid antrum is illustrated. The anterior internal and inferior surface of the antrum is bounded by the semi-circulars. This technique is the method employed when operative work is indicated upon the semi-circular canal and vestibule.

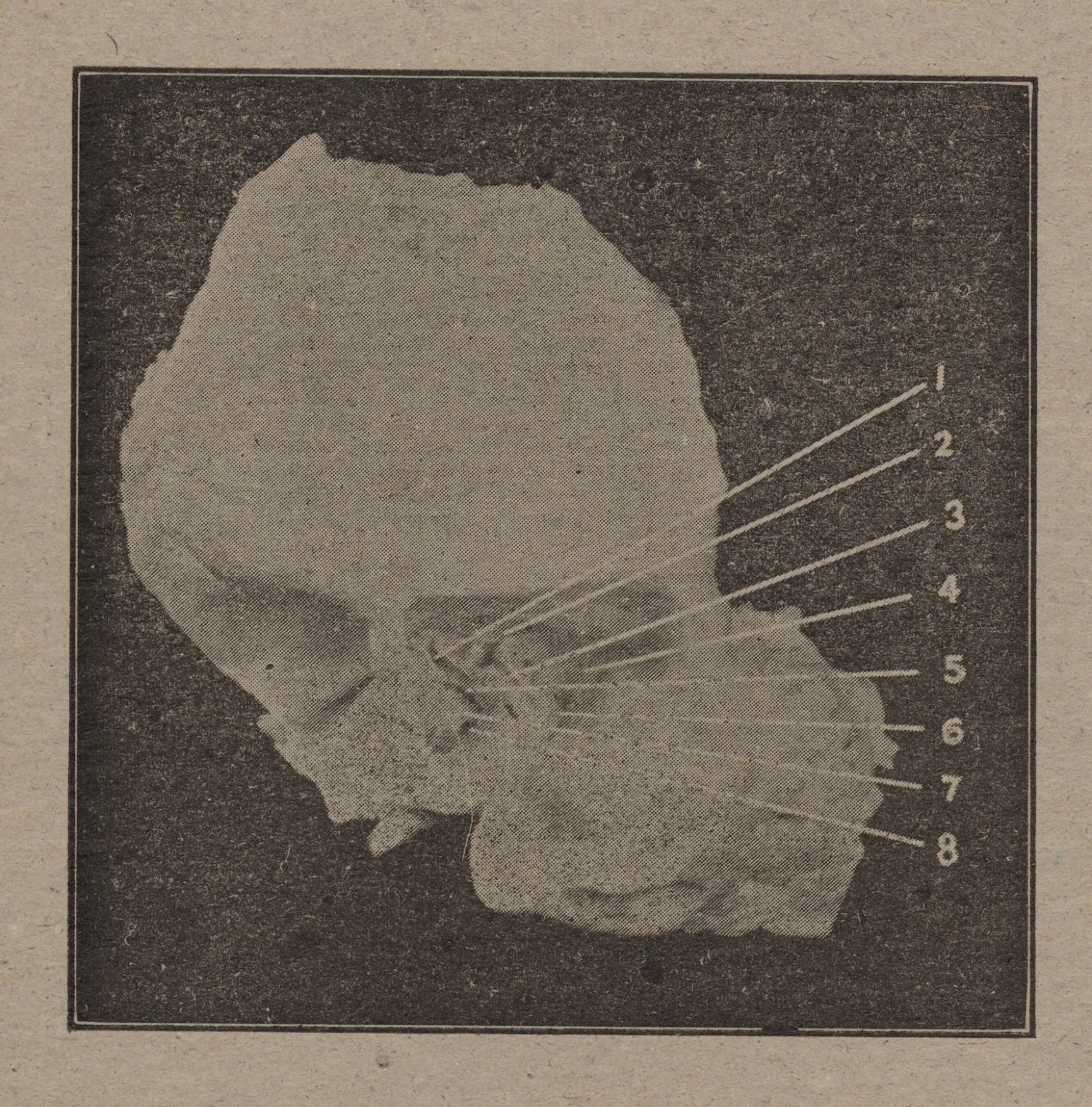

The figures indicate—

- 1—Ant. Tympanic Facial Foramen
- 2-Superior Semi-Circular Canal
- 3-External (Horizontal) Semi-Circular Canal
- 4—Mastoid Antrum
- 5-Oval Window
- 6-Posterior Semi-Circular Canal
- 7—Promontory
- 8-Round Window

Copyrighted, 1911, by Imperial Publishing Co.

IMPERIAL PUBLISHING COMPANY

- - NEW YORK

