RELATION OF EXTERNAL AND SUPERIOR SEMICIRCULAR CANALS TO ADITUS AND FALLOPIAN CANAL

In this specimen the regular radical operation has been performed. The zygomatic root and tympanic attic cells and all mastoid cells have been removed including the entire posterior auditory canal wall down to the tympanic or annular ring. The superior and external semi-circular canals and the fallopian canal are opened. The relation of these canals to the aditus ad. antrum floor is demonstrated.

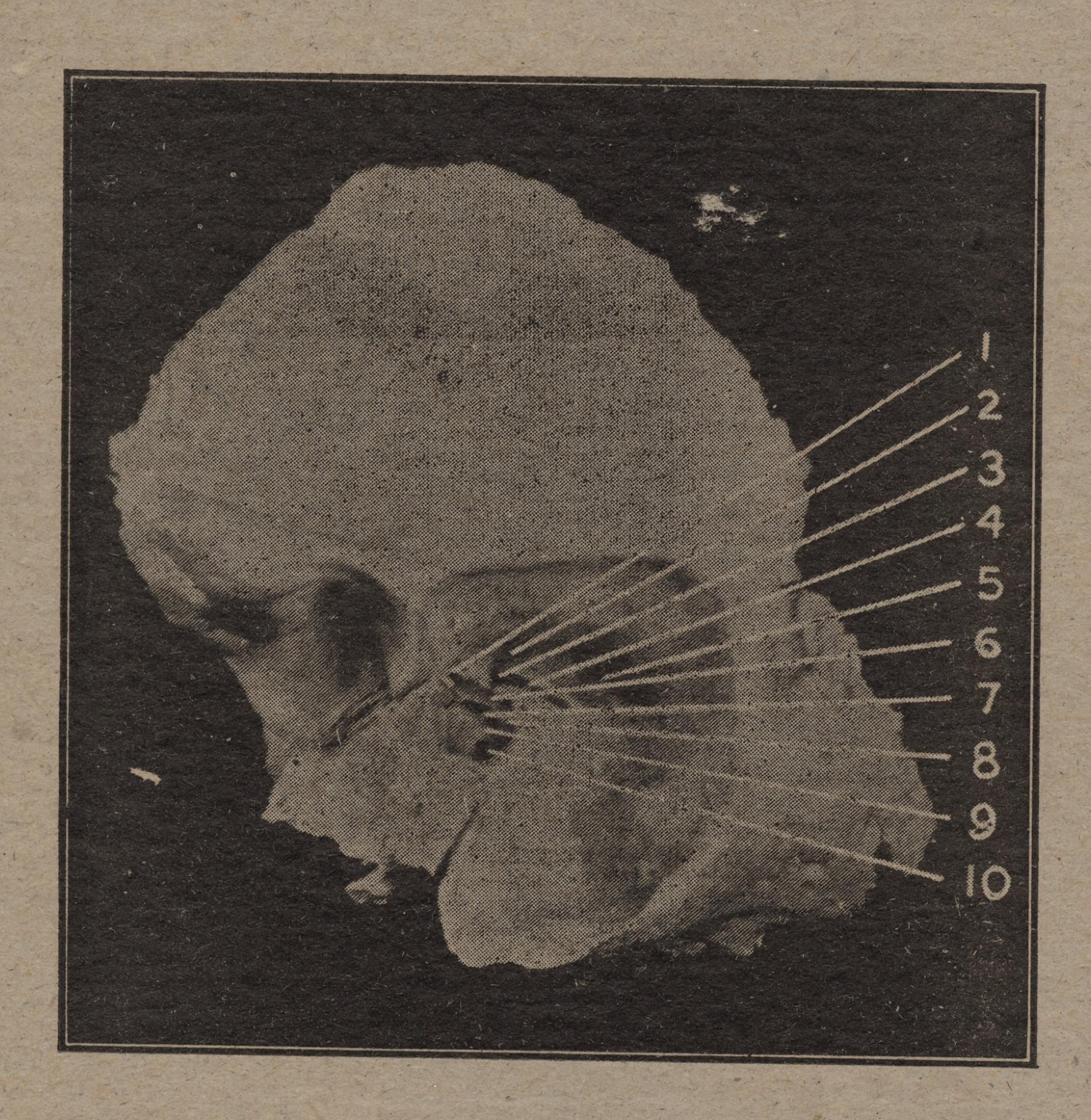

The figures indicate—

- 1—Ant. Tympanic Facial Foramen
- 2-Superior Semi-Circular Canal
- 3—Opening of Vestibule
- 4-Ext. or Horizontal Semi-Circular Canal
- 5—Mastoid Antrum
- 6-Transverse Facial Canal (Fallopian)
- 7-Oval Window
- 8-Pyramid
- 9-Promontory
- 10-Round Window

Copyrighted, 1911, by Imperial Publishing Co.

IMPERIAL PUBLISHING COMPANY

- NEW YORK

