## IMPERIAL STEREOSCOPIC ANATOMY OF THE HEAD AND NECK

## OSSICULAR RELATION TO ADITUS AD. ANTRUM

This section has been sawed perpendicularly through the center of the external auditory canal, meeting a lateral sectional sawing through the eustachian tube at the posterior margin of the annular ring. The malleus, incus and stapes are in situ. The body of the incus hes in the tympanic mouth of the aditus ad. antrum. The stapes is visible just to the left of the long process of the malleus. The mastoid antrum opening shows above the body of the incus; horse-hair bristles pass through the channels of the descending facial canal and the chorda tympani.

The figures indicate-

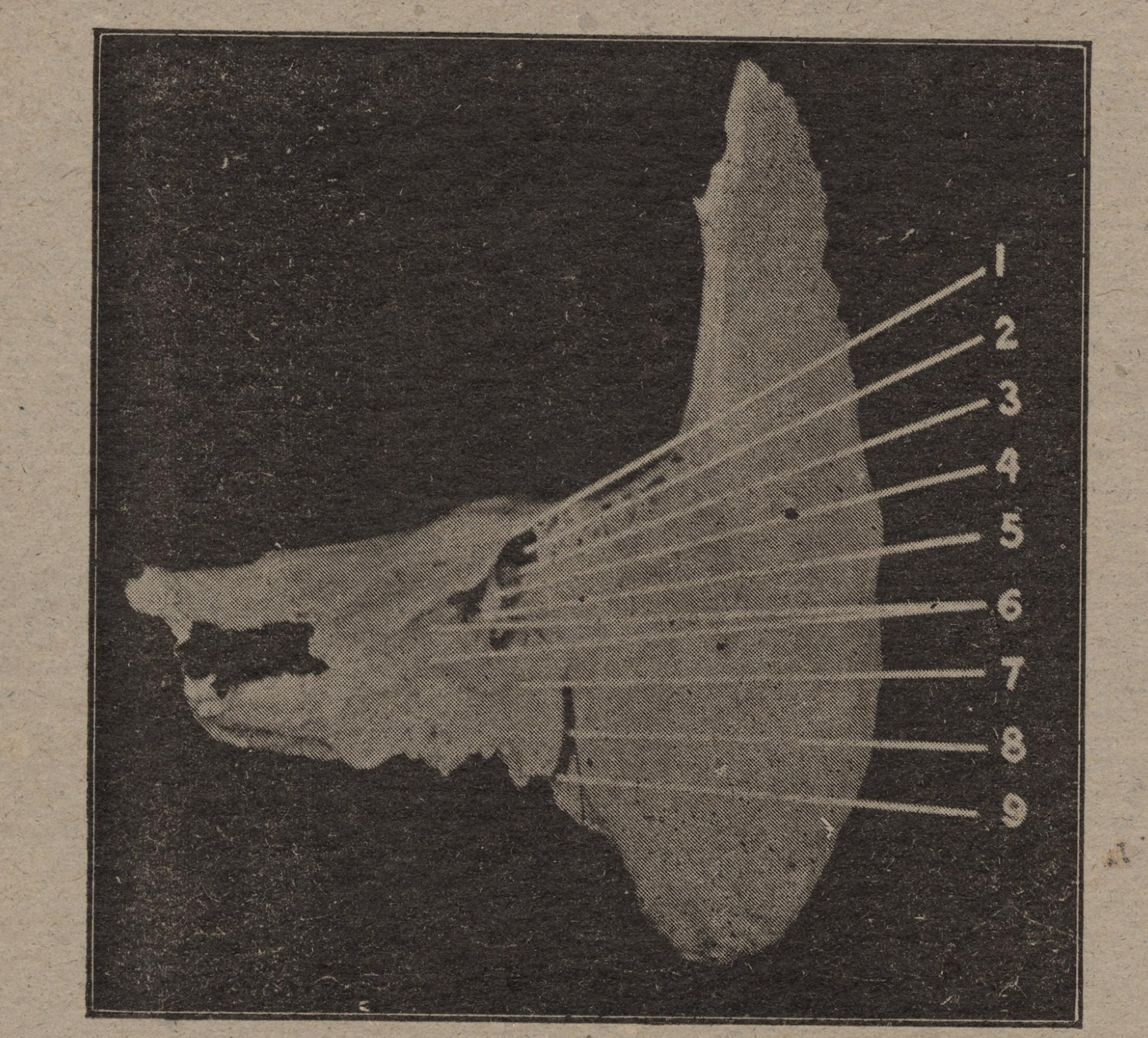

1—Tympanic Tegmen
2—Mastoid Antrum Opening (Tympanic Mouth)
3—Incus (Body)
4—Malleus
5—Stapes
6—Eustachian Tube
7—Annular Ring
8—Horse Hair Passing Through Descending Facial Canal
9—Stylo Mastoid Foramen

Section-X-No. 16

Copyrighted, 1911, by Imperial Publishing Co.

## IMPERIAL PUBLISHING COMPANY - - - NEW YORK

