## IMPERIAL STEREOSCOPIC ANATOMY OF THE HEAD AND NECK

## DESCENDING FORTION OF LATERAL SINUS

**ANTERIORLY PLACED.** The opening into the mastoid antrum in this specimen is very small (4 m.m.), due to the encroacling upon it of the lateral sinus in this region. The mastoid cells are few and shallow. The internal table, covering the lateral sinus, fills almost completely the entire posterior and central portion of the mastoid process. This sinus is very superficial to the external cortex, especially at its superior turn (2 m.m.).

The figures indicate-

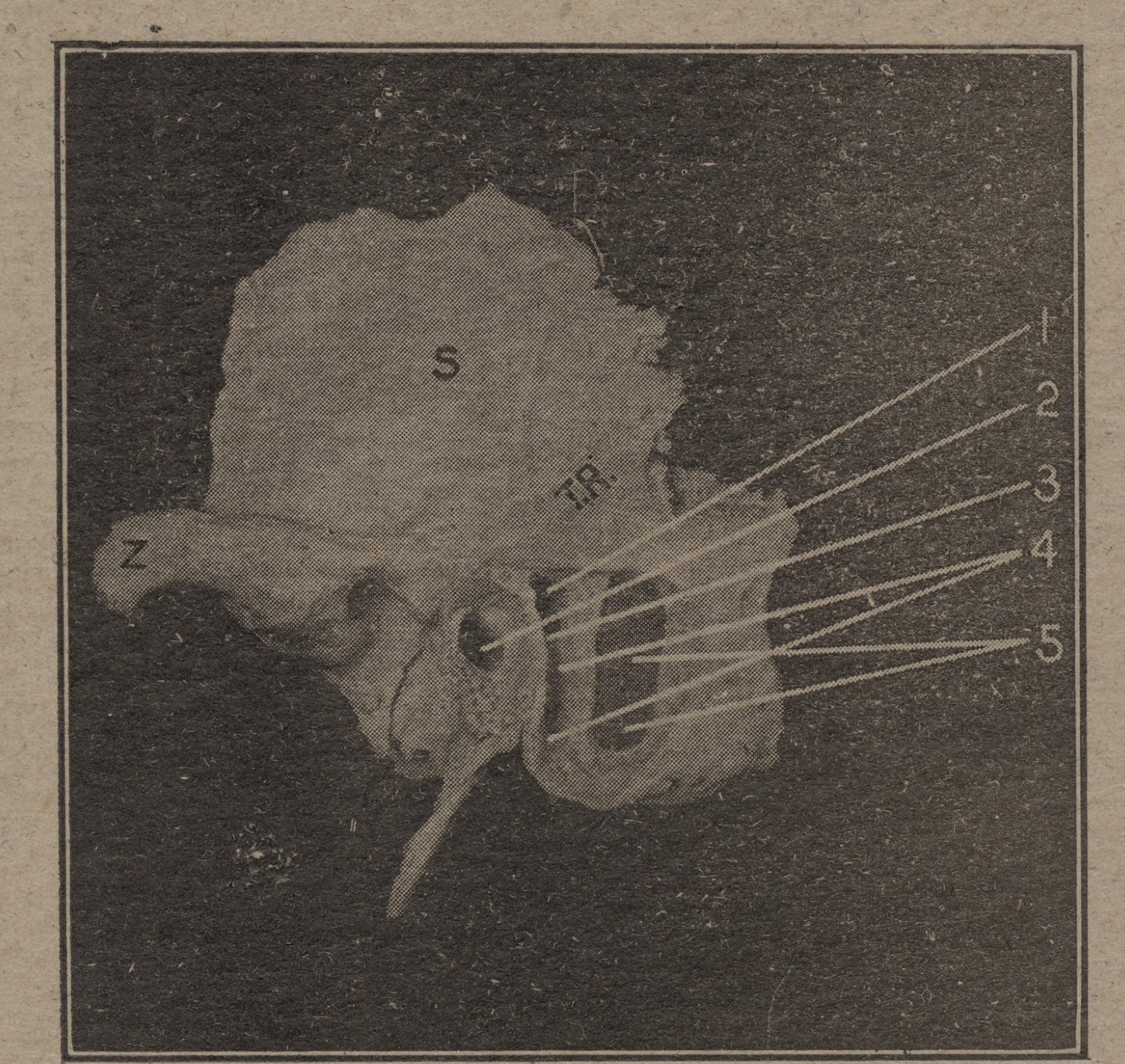

1—Mastoid Antrum Opening
2—Tympanum
3—Posterior Auditory Canal Wall
4—Mastoid Cell Space Between Canal Wall and Lateral Sinus

Section X. --N-0.7

5-Ascending Portion of Sinus

## Copyrighted, 1911, by Imperial Publishing Co.

## IMPERIAL PUBLISHING COMPANY - - - NEW YORK

