FRONTAL SINUS No. 8

Posterior view of a vertical transverse bilateral section of the face, showing a specimen that has two large frontal sinuses with a complete septum. The right sinus extends back over the orbit and down through the region of the anterior ethmoidal cells, continuing into the maxillary sinus, thus making one common cavity of the frontal sinus, anterior ethmoidal cells, and the maxillary sinus. The rim of bone surrounding the orbit for two-thirds of the way is thin and shell-like.



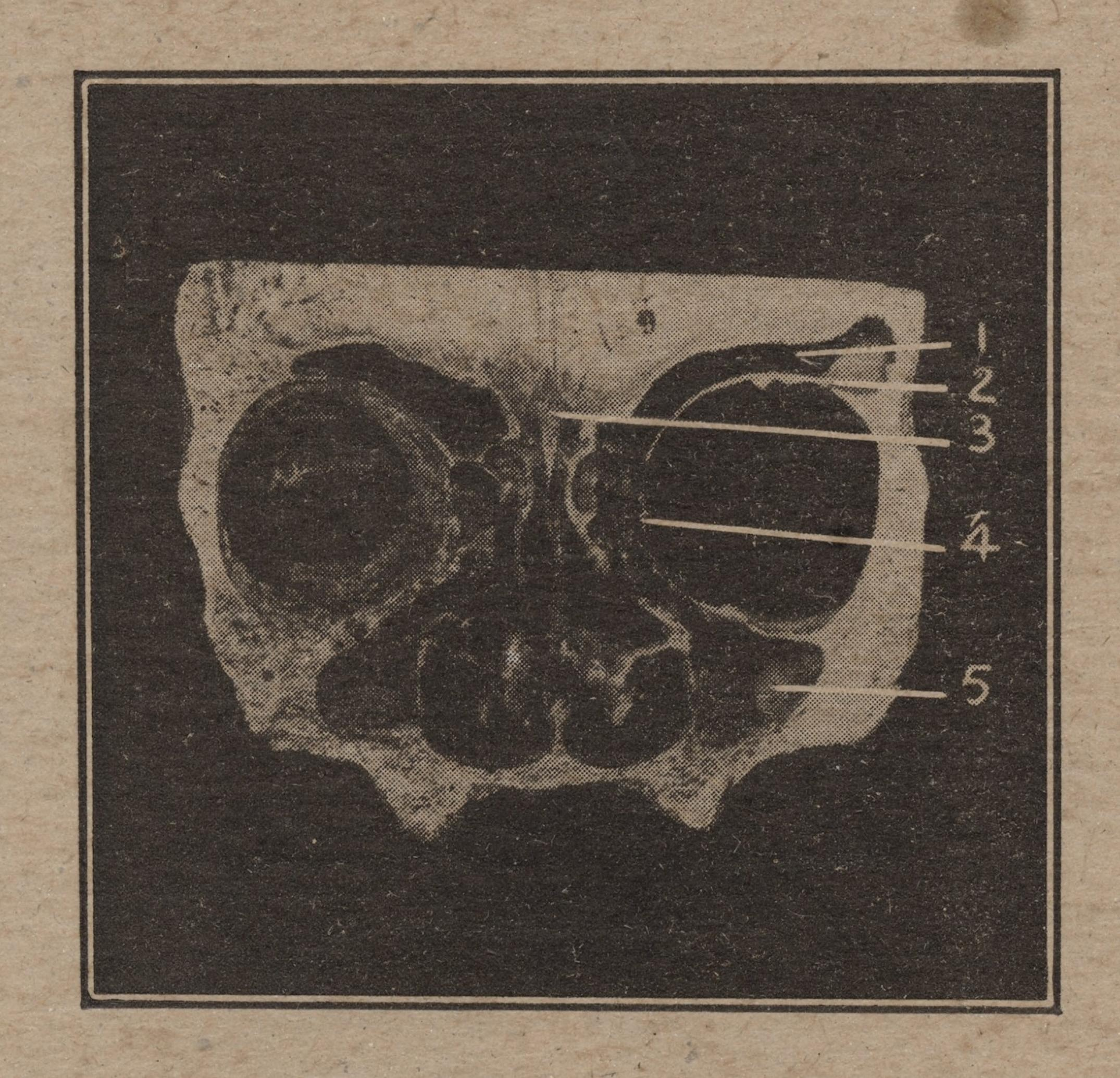

- 1—Large Frontal Sinus
- 2-Rim of Orbit
- 3-Crista Galli
- Direct Communication Between Frontal and Maxillary Sinuses
- 5-Maxillary Sinus

Copyrighted by Dr. M. H. Cryer, 1909

IMPERIAL PUBLISHING COMPANY - - - NEW YORK

