## DEVELOPMENT OF THE EXTERNAL AUDITORY CANAL No. 2

This stereogram is made from the under-surface of a child's skull at the time of birth. The condyloid process is in close juxtaposition to the auditory process. The process is somewhat thicker than that shown in No. 1, card 83. The external tympanic membrane has been preserved, but has no bony protection at this period. These unprotected parts are often injured at the time of birth by the use of forceps. For some time after birth they should be guarded.

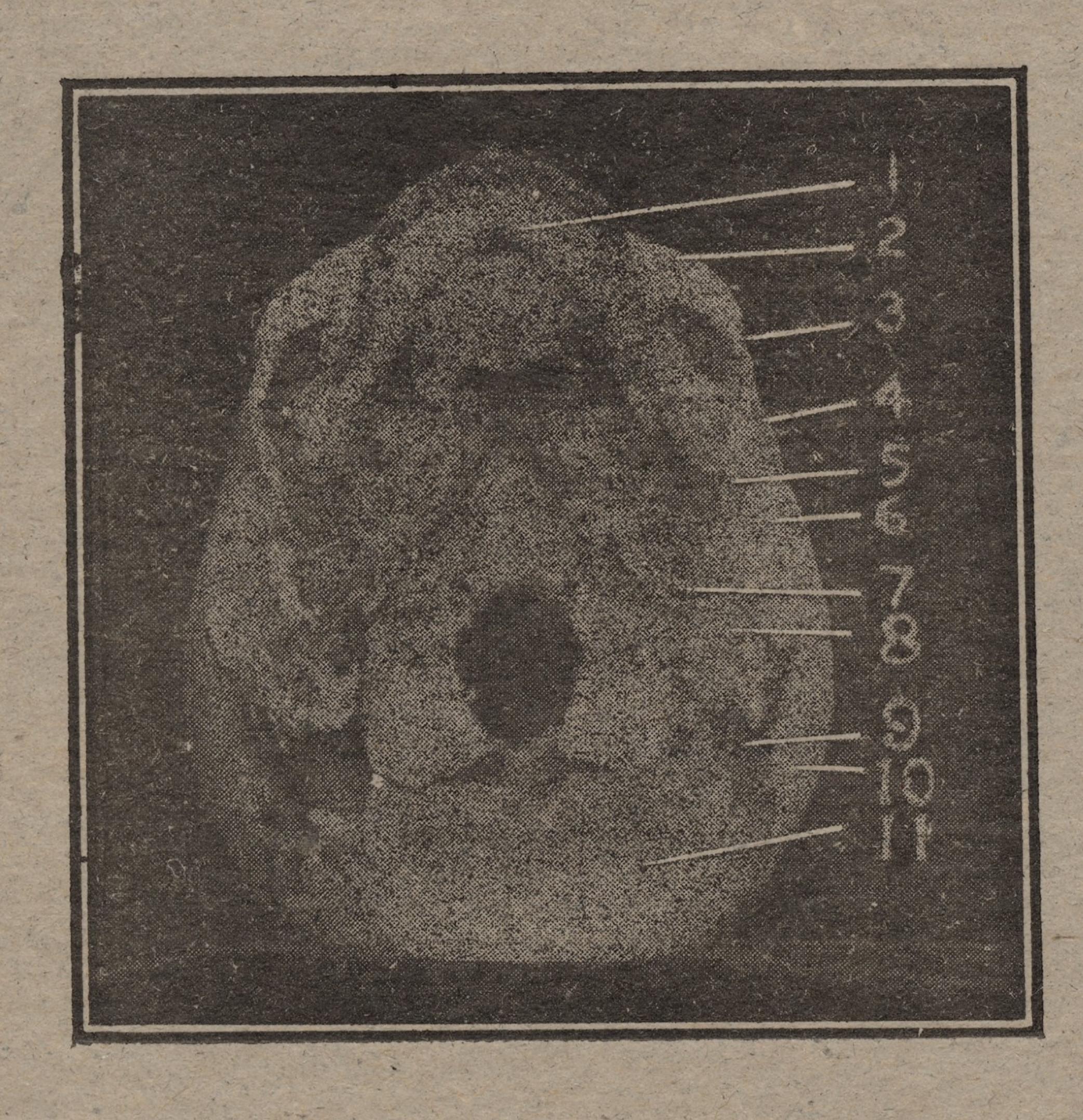

## The figures indicate—

- 1-Mandible
- 2-Malar Bone
- 3--Zigomatic Arch
- 4—Greater Wing of Sphenoid Bone
- 5—Temporo-Mandibular Articulation
- 6— quamous Portion of Temporal Bone
- 7—Auditory Ring
- 8-Mastoid Process
- 9-Fontanelle
- 10-Parietal Bone
- 11—Occipital Bone

Copyrighted by Dr. M. H. Cryer, 1909

IMPERIAL PUBLISHING COMPANY - . . .

NEWYORK

