IMPACTED TEETH No. 2

This Stereogram gives a view of an impacted lower third molar, its position being on the inner side of the jaw, resting immediately upon the inferior dental nerve and vessels. It also rests in close relation to the mylohyoid muscle. In extracting a tooth in such position, great care should be taken not to wound the floor of the mouth or the nerves and vessels which are so closely associated with it.

The figures indicate—



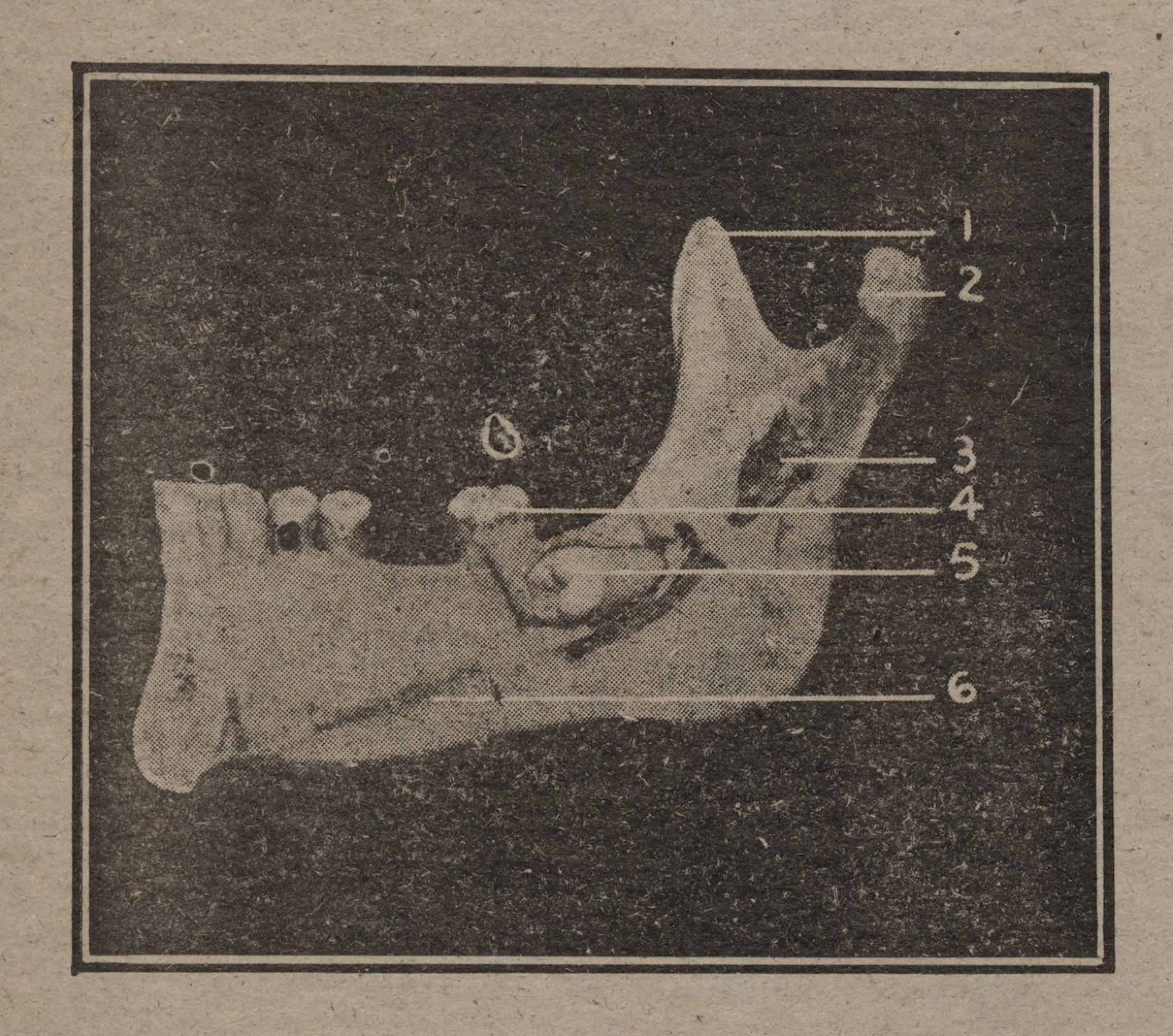

- 1—Coronoid Process
- 2—Condyloid Process
- 3—Inferior Dental Nerve and Vessels
- 4-Second Molar
- 5-Impacted Third Molar
- 6—Submaxillary Fossa

Copyrighted by Dr. M. H. Cryer, 1909

IMPERIAL PUBLISHING COMPANY

NEWYORK

