IMPACTED TEETH No. 1

This Stereogram gives two views of a mandible. The lower picture shows an impacted lower third molar lying horizontally with its occluding surface resting against the posterior root of the second molar tooth. The upper picture shows the tooth removed, making clear that resorption has taken place, exposing the root canal of the second molar, which more than likely caused pain and eventually the devitalization of the pulp. As the roots of the teeth were pressing in the region of the inferior dental nerve it is possible that the function of the nerve was interfered with, which would cause neuralgia.

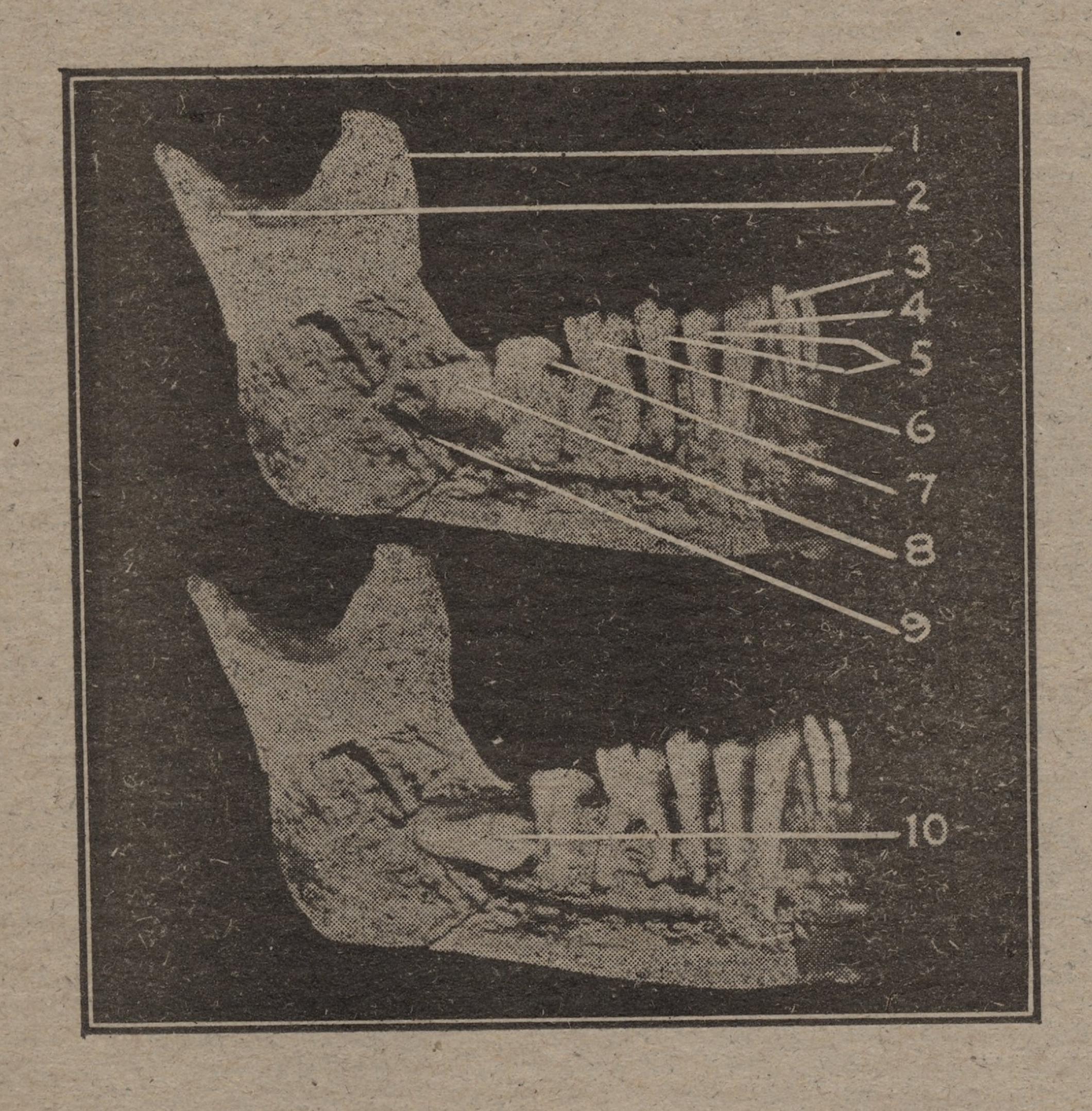

The figures indicate—

- 1-Coronoid Process
- 2--Condyloid Process
- 3—Incisor Teeth
- 4—Canine Teeth
- 5—Permolar Teeth
- 6-First Molar Teeth
- 7—Second Molar Teeth
- 8—Socket for Impacted Third Molar Tooth
- 9-Inferior Dental Canal
- 10-{ Impacted Third Molar Tooth Replaced in its Socket

Copyrighted by Dr. M. H. Cryer 1909

IMPERIAL PUBLISHING COMPANY

NEWYORK

