THE NASAL CHAMBER SAGITTAL SECTION No. 2

Made from two subjects showing great variations in the depth and size of the external walls of the nasal chambers. The upper picture shows four meati, while in the lower there are but three. In some specimens five meati are found. A composite picture of these two will give a fair average of the external wall of the usual nasal chamber.

The figures indicate—

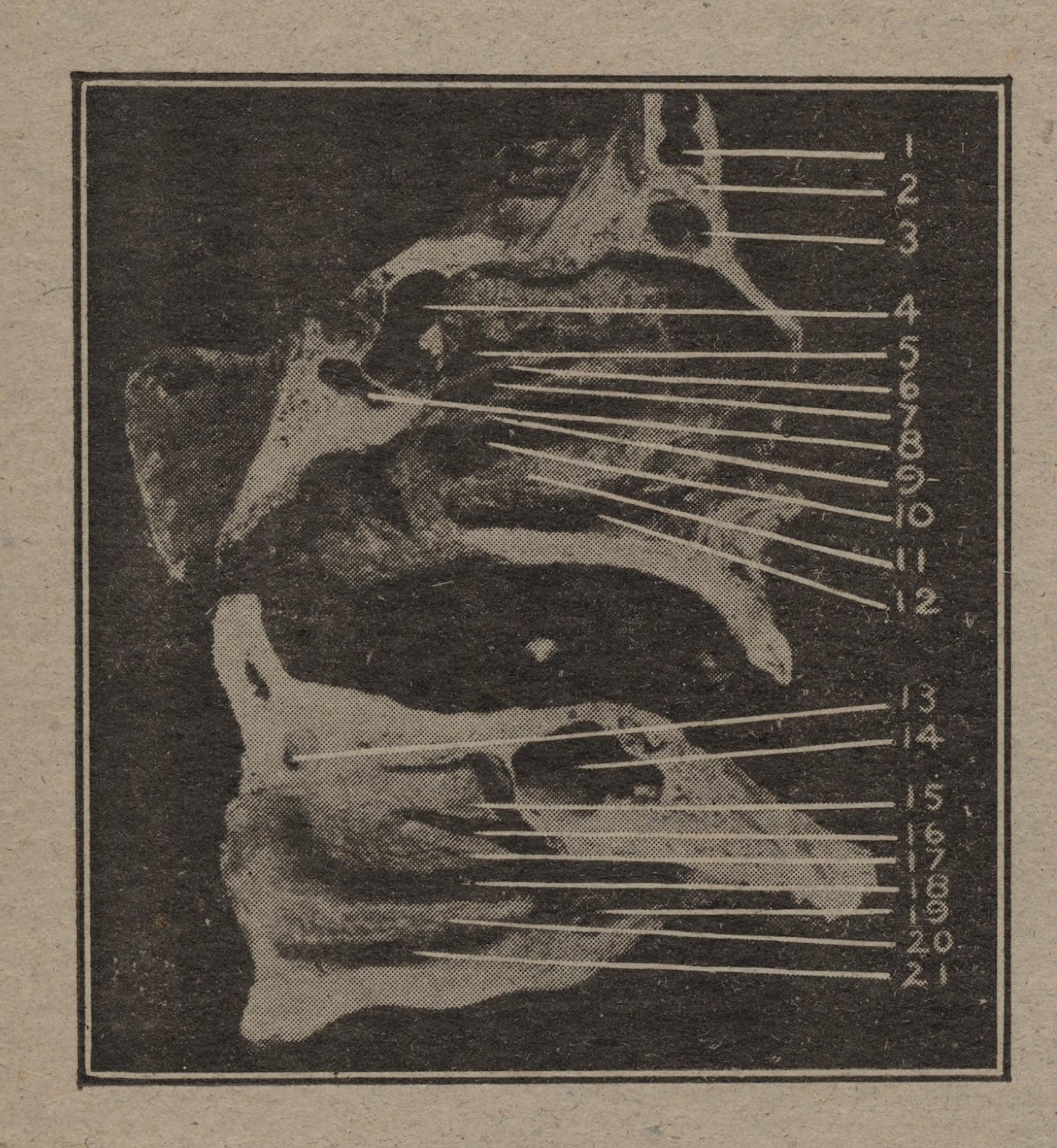

- 1—Left Frontal Sinus
- 2—Right Frontal Sinus
- 3—Left Frontal Sinus
- 4—Left Sphenoidal Sinus
- 5—Fourth or Supreme Meatus
- 6—Superior Turbinated Bone
- 7—Superior Meatus
- 8—Right Sphenoidal Sinus
- 9-Middle Turbinated Bone
- 10-Middle Meatus
- 11-Inferior Turbinated Bone

- 12-Inferior Meatus
- 13-Frontal Sinus
- 14—Sphenoidal Sinus
- 15-Superior Turbinated Bone
- 16—Superior Meatus
- 17-Middle Turbinated Bone
- 18-Middle Meatus
- 19—Orifice of Eustachian Tube
- 20-Inferior Turbinated Bone
- 21-Inferior Meatus

Copyrighted by Dr. M. H. Cryer, 1909

IMPERIAL PUBLISHING COMPANY -

NEWYORK

