## IMPERIAL STEREOSCOPIC ANATOMY OF THE HEAD AND NECK

## HORIZONTAL SECTION No. 3

Section -IX -- No. 14

- · NEW YORK

The stereogram from a dried skull shows the roof of the mouth, the occlusal, and lingual surfaces of the teeth, and the posterior portion of the nose, the anatomy of which last is nearly typical. On the left side of the mouth just posterior to the incisor teeth there is a pathological opening caused by a dento-alveolar abscess. This opening extends through the bone and the alveolar process to the anterior or facial surface of the bone.

The figures indicate—

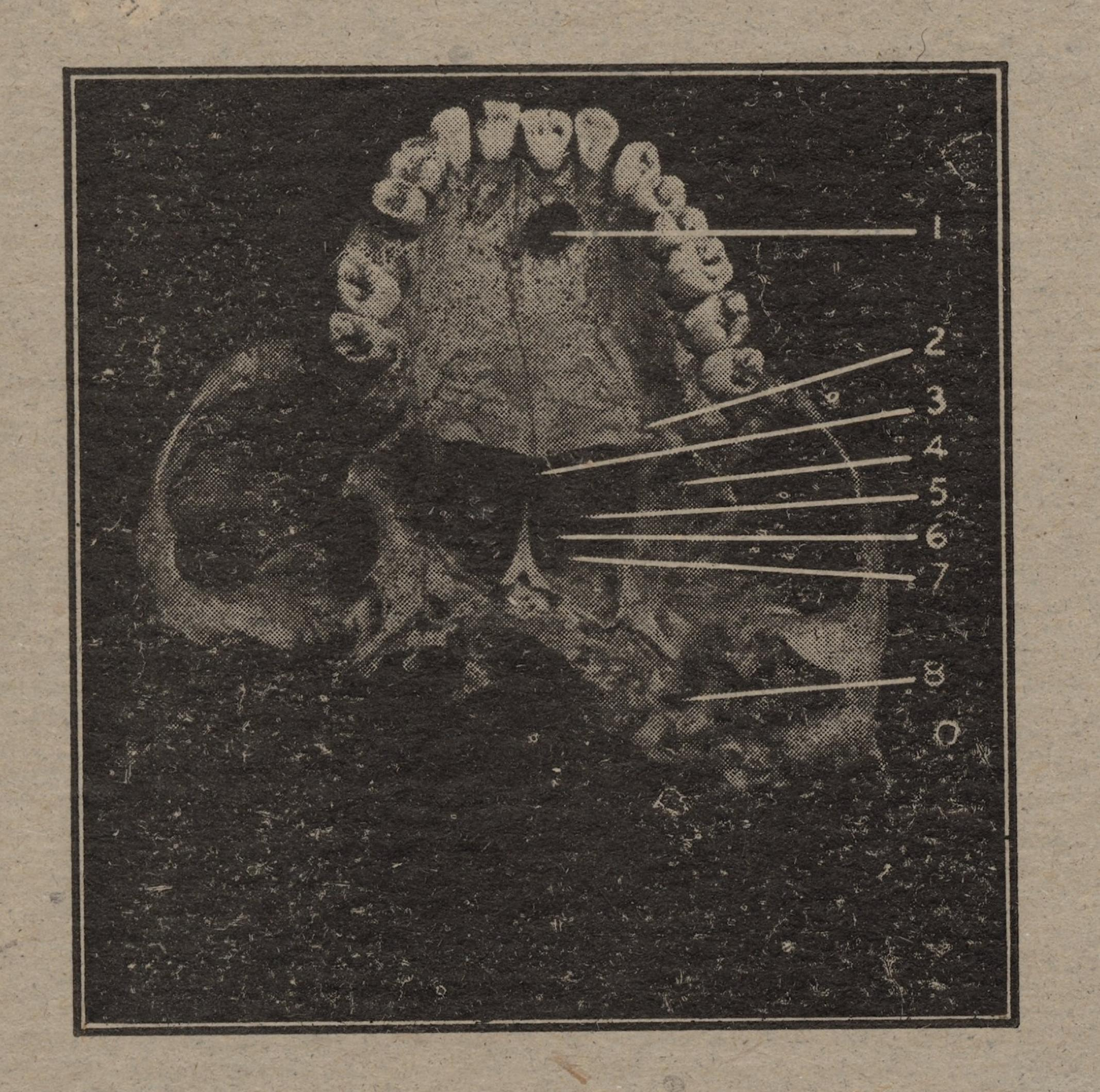

1—Necrotic Opening
2—Posterior Palatine Canal
3—Nasal Septum
4—Pterygoid Fossa
5—Inferior Turbinate Bone
6—Middle Turbinate Bone
7—Superior Turbinate Bone.
8—Foramen Ovale

Copyrighted by Dr. M. H. Cryer, 1909

## IMPERIAL PUBLISHING COMPANY - - -

