VERTICAL TRANSVERSE BILATERAL SECTION No. 7

Posterior view of a section cut back of the first molar teeth. The maxillary sinuses are almost cuboidal in shape and extend down below the floor of the nasal fossae, inward toward the median line, outward to the molar bones, and upward to the ethmoidal cells. The inner walls are not so straight as those shown in pictures of typical skulls. Starting at the floor of the antrum, almost over the center of the dome of the mouth, the inner wall as it extends upward curves outwardly, then inwardly to the point at which the inferior turbinate projects into the nasal chamber. This formation leaves a very narrow or contracted nasal cavity.

The figures indicate—

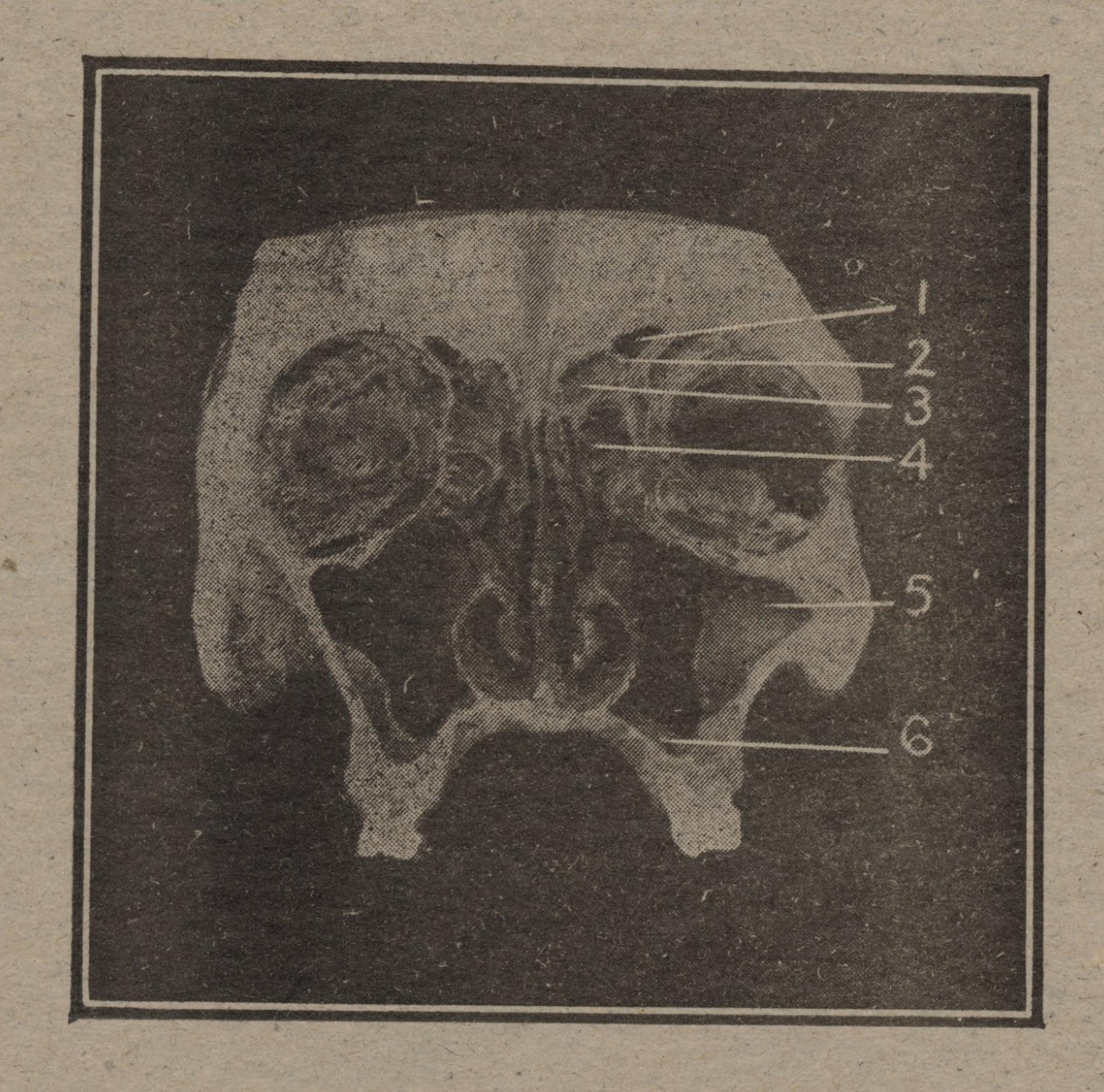

- 1-Frontal Sinus
- 2—Septum in Frontal Sinus
- 3-Frontal Sinus
- 4—Ethmoidal Sinus
- 5-Maxillary Sinus
- 6-Root of Molar Tooth

Copyrighted by Dr. M. H. Cryer, 1309

IMPERIAL PUBLISHING COMPANY - - - - -

NEWYORK

